# G. Laboratory, Medical and Other Findings:

þб b7C

1.	Ithaca, Model M1911-A1, .45 caliber pistol, serial number 2102279:
provided the	investigating Agents with an Ithaca, Model M1911-A1, .45 caliber pistol
which her brother,	believes was owned by J.W. Milam and used to kill Emmett Till. The
pistol had been owned	by the father and was given to



was inspect	ed by Ithaca inspector	04	•	ьб b7С
Late	nt print analysis was conducted on	this weapon; however, no	o latent prints of value were	<b>;</b>
detected.205	This weapon was test fired in the	laboratory and was found	to function normally. 206	•
		Cristo Park	7.	
	No.	Water.		
•				
	Clint Shurden Plantati	on, Headquarters Barn, Circa	1955	
			· .	
	2. Identification and Sea	reh of	Barn: A review of	
the trial tran	script, published accounts, photog	raphs and information fro	m individuals, identified	
	Drew, Mississippi as the	e location of the former C	lint Shurden Plantation. Th	ne b
property is	currently owned by	and		,b
Situated on	the property are that app	ear to have been standing	g in 1955.	
	traveled to Mississippi du	ring April 2005 and visite	ed the property in the	
company of	investigators. During the tour of t	he property explain	ned the layout of the proper	· b ty b
	· ·			• "
			Mi	.sc 'C
		97		

2	screams on August 28, 1  Additionally	·	oy Bryant in 1985,	was taken to the	property by E	Bryant
7D	and told that Till had be	en tortured/murdered	inside the barn. Th	e photograph ta	ken by	in
	the presence of Roy Bry	ant is depicted below:	•		:	
		Barn Identified by	Roy Bryant in 1985			
	0 14 10 000				· : .	
		5, a search was condu		٠	The se	1. 6
	included the removal an 1955 and the use of lum items believed to be pos	inal on framing believ	ed to exist in 1955	. Seized during	the search wer	DA
					1	

revealed three of these fragments to be animal bones and the remain two items as rocks. 209  3. Exhumation & Autopsy of Remains: Pursuant to an Illinois State Court Or on June 1, 2005 the remains interred at the Burr Oak Cemetery, Alsip, Illinois, in a grave mark be that of Emmett Louis Till, were exhumed. 210,211 Pollowing the exhumation of the gravesite, vault containing the casket and remains were transported to the Cook County Medical Examine Office. The vault was opened, the casket removed from the vault, and the remains removed from the casket. Following removal of the remains from the casket, an autopsy was performed under the direction o Chief Medical Examiner, Cook County, Illinois. 212,213, a. CT Examination: Upon removal from the casket, and prior to any phy examination, the remains were transported to the John H. Stroger, Jr. Hospital of Cook County subjected to CT testing. The examination revealed there were extensive and dramatic fractures the skull, metallic fragments were identified in the cranium, and a vertical symphyseal fracture right capitate bone was observed. The distal left femur was fractured. A possible subtle fracture right capitate bone was observed in the right wrist, as well as a fracture to the left lunate bone of left wrist. 215, 216			•
3. Exhumation & Autopsy of Remains: Pursuant to an Illinois State Court On June 1, 2005 the remains interred at the Burr Oak Cemetery, Alsip, Illinois, in a grave mark be that of Emmett Louis Till, were exhumed. 210,211 Pollowing the exhumation of the gravesite, vault containing the casket and remains were transported to the Cook County Medical Examine Office. The vault was opened, the casket removed from the vault, and the remains removed from casket. Following removal of the remains from the casket, an autopsy was performed under the direction of Chief Medical Examiner, Cook County, Illinois. 212,213,  a. CT Examination: Upon removal from the casket, and prior to any phy examination, the remains were transported to the John H. Stroger, Jr. Hospital of Cook County subjected to CT testing. The examination revealed there were extensive and dramatic fractures the skull, metallic fragments were identified in the cranium, and a vertical symphyseal fracture thyroid cartilage was observed. The distal left femur was fractured. A possible subtle fracture right capitate bone was observed in the right wrist, as well as a fracture to the left lunate bone of left wrist. 215, 216	reve	aled three of these fragments to be an	imal bones and the remainir
on June 1, 2005 the remains interred at the Burr Oak Cemetery, Alsip, Illinois, in a grave mark be that of Emmett Louis Till, were exhumed. 210, 211 Following the exhumation of the gravesite, vault containing the casket and remains were transported to the Cook County Medical Examiner. Office. The vault was opened, the casket removed from the vault, and the remains removed from the vault, and the remains removed from the casket. Following removal of the remains from the casket, an autopsy was performed under the direction of Chief Medical Examiner, Cook County, Illinois. 212, 213, a. CT Examination: Upon removal from the casket, and prior to any phy examination, the remains were transported to the John H. Stroger, Jr. Hospital of Cook County subjected to CT testing. The examination revealed there were extensive and dramatic fractures the skull, metallic fragments were identified in the cranium, and a vertical symphyseal fracture thyroid cartilage was observed. The distal left femur was fractured. A possible subtle fracture right capitate bone was observed in the right wrist, as well as a fracture to the left lunate bone of left wrist. 215, 216	two items as rocks. 209	:	
be that of Emmett Louis Till, were exhumed. 210, 211 Pollowing the exhumation of the gravesite, vault containing the casket and remains were transported to the Cook County Medical Examine Office. The vault was opened, the casket removed from the vault, and the remains removed from casket. Following removal of the remains from the casket, an autopsy was performed under the direction on Chief Medical Examiner, Cook County, Illinois. 212, 213, a. CT Examination: Upon removal from the casket, and prior to any phy examination, the remains were transported to the John H. Stroger, Jr. Hospital of Cook County subjected to CT testing. The examination revealed there were extensive and dramatic fractures the skull, metallic fragments were identified in the cranium, and a vertical symphyseal fracture thyroid cartilage was observed. The distal left femur was fractured. A possible subtle fracture right capitate bone was observed in the right wrist, as well as a fracture to the left lunate bone collect wrist. 215, 216	3. Exhumation	& Autopsy of Remains: Pursuant	to an Illinois State Court Ord
vault containing the casket and remains were transported to the Cook County Medical Examine.  Office. The vault was opened, the casket removed from the vault, and the remains removed from the vault, and the remains removed from the casket. Following removal of the remains from the casket, an autopsy was performed under the direction of Chief Medical Examiner, Cook County, Illinois. 212, 213, a. CT Examination: Upon removal from the casket, and prior to any phy examination, the remains were transported to the John H. Stroger, Jr. Hospital of Cook County subjected to CT testing. The examination revealed there were extensive and dramatic fractures the skull, metallic fragments were identified in the cranium, and a vertical symphyseal fracture thyroid cartilage was observed. The distal left femur was fractured. A possible subtle fracture right capitate bone was observed in the right wrist, as well as a fracture to the left lunate bone of left wrist. 215, 216	on June 1, 2005 the remains int	terred at the Burr Oak Cemetery, Alsi	ip, Illinois, in a grave marke
Office. The vault was opened, the casket removed from the vault, and the remains removed from casket. Following removal of the remains from the casket, an autopsy was performed under the direction on Chief Medical Examiner, Cook County, Illinois. 212, 213, a. CT Examination: Upon removal from the casket, and prior to any phy examination, the remains were transported to the John H. Stroger, Jr. Hospital of Cook County subjected to CT testing. The examination revealed there were extensive and dramatic fractures the skull, metallic fragments were identified in the cranium, and a vertical symphyseal fracture thyroid cartilage was observed. The distal left femur was fractured. A possible subtle fracture right capitate bone was observed in the right wrist, as well as a fracture to the left lunate bone of left wrist. 215, 216	be that of Emmett Louis Till, w	vere exhumed. <sup>210, 211</sup> Following the ex	xhumation of the gravesite, t
Chief Medical Examiner, Cook County, Illinois. 212, 213, a. CT Examination: Upon removal from the casket, and prior to any phy examination, the remains were transported to the John H. Stroger, Jr. Hospital of Cook County subjected to CT testing. The examination revealed there were extensive and dramatic fractures the skull, metallic fragments were identified in the cranium, and a vertical symphyseal fracture thyroid cartilage was observed. The distal left femur was fractured. A possible subtle fracture right capitate bone was observed in the right wrist, as well as a fracture to the left lunate bone of left wrist. 215, 216	vault containing the casket and	remains were transported to the Coo	k County Medical Examiner
Chief Medical Examiner, Cook County, Illinois. 212, 213, a. CT Examination; Upon removal from the casket, and prior to any phy examination, the remains were transported to the John H. Stroger, Jr. Hospital of Cook County subjected to CT testing. The examination revealed there were extensive and dramatic fractures the skull, metallic fragments were identified in the cranium, and a vertical symphyseal fracture thyroid cartilage was observed. The distal left femur was fractured. A possible subtle fracture right capitate bone was observed in the right wrist, as well as a fracture to the left lunate bone of left wrist. 215, 216	Office. The vault was opened,	the casket removed from the vault, a	nd the remains removed fror
a. <u>CT Examination</u> : Upon removal from the casket, and prior to any phy examination, the remains were transported to the John H. Stroger, Jr. Hospital of Cook County subjected to CT testing. The examination revealed there were extensive and dramatic fractures the skull, metallic fragments were identified in the cranium, and a vertical symphyseal fracture thyroid cartilage was observed. The distal left femur was fractured. A possible subtle fracture right capitate bone was observed in the right wrist, as well as a fracture to the left lunate bone of left wrist. <sup>215, 216</sup>	casket. Following removal of t	the remains from the casket, an autop	sy was performed under the
examination, the remains were transported to the John H. Stroger, Jr. Hospital of Cook County subjected to CT testing. The examination revealed there were extensive and dramatic fractures the skull, metallic fragments were identified in the cranium, and a vertical symphyseal fracture thyroid cartilage was observed. The distal left femur was fractured. A possible subtle fracture right capitate bone was observed in the right wrist, as well as a fracture to the left lunate bone of left wrist. 215, 216	direction of	Chief Medical Examiner, Co	ook County, Illinois. 212, 213, 2
subjected to CT testing. The examination revealed there were extensive and dramatic fractures the skull, metallic fragments were identified in the cranium, and a vertical symphyseal fracture thyroid cartilage was observed. The distal left femur was fractured. A possible subtle fracture right capitate bone was observed in the right wrist, as well as a fracture to the left lunate bone of left wrist. 215, 216	a. <u>CT E</u> x	camination: Upon removal from the	casket, and prior to any phys
the skull, metallic fragments were identified in the cranium, and a vertical symphyseal fracture thyroid cartilage was observed. The distal left femur was fractured. A possible subtle fracture right capitate bone was observed in the right wrist, as well as a fracture to the left lunate bone of left wrist. 215, 216	examination, the remains were	transported to the John H. Stroger, J.	. Hospital of Cook County a
thyroid cartilage was observed. The distal left femur was fractured. A possible subtle fracture right capitate bone was observed in the right wrist, as well as a fracture to the left lunate bone of left wrist. 215, 216	subjected to CT testing. The ex	kamination revealed there were exten	sive and dramatic fractures
right capitate bone was observed in the right wrist, as well as a fracture to the left lunate bone of left wrist. 215, 216	the skull, metallic fragments w	ere identified in the cranium, and a ve	ertical symphyseal fracture o
left wrist. <sup>215, 216</sup>	thyroid cartilage was observed.	The distal left femur was fractured.	A possible subtle fracture of
200	right capitate bone was observe	ed in the right wrist, as well as a fract	ure to the left lunate bone of
· •	left wrist. 215, 216		
· ·	~		•
_			·
			t, 

Misc o/s

Misc o

b. <u>Forensic Dental Examination</u>: Dental examination of the remains was conducted to establish the approximate age of the subject and to conduct a photographic comparison of dental details. The dental development and the tooth eruption of the remains revealed that the estimated mean dental age of the remains was 14.6 years, with a standard deviation of one year. <sup>217</sup>

Family photographs of Emmett Till, taken during his lifetime, were obtained and provided to the Cook County Medical Examiner for use in a forensic dental examination. <sup>218</sup> Examination of the ante mortem photographs revealed a distinctive gap or space between the maxillary left lateral incisor and the maxillary left canine. Measurements taken on the ante mortem photograph revealed an angle of 74 degrees for the proximal angle of this gap. Postmortem examination of this gap revealed an angle of 77 degrees for the proximal angle of this gap.

A photographic comparison wherein the superimposition of the left maxillary lateral incisor and maxillary left canine teeth were compared to an overlay of the ante mortem and post mortem dental images. This comparison revealed a concordance of both the anatomic contours of the incisal one-third of these teeth and their proximal angles.

The dental examination concluded that based on a reasonable degree of dental certainty, the dental age, and proximal angle comparisons, are consistent with that of Emmett Louis Till.

-		
217		
218	·	Misc O/



Emmett Till, circa December 1954



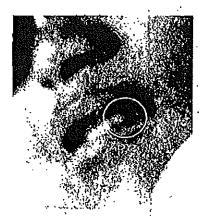

Inset of Cap in Teeth;

b6 b7C

102

c. Evidence of Injury: The autopsy revealed the following evidence of injury to the

remains: 219 b6 b7C Misc O/S

103

# d. Mitochondrial DNA Examination:

b6 b7C	(1.) Till Family Genealogy: The data presented on t	he chart below
was pro	ovided by other data sources, and verified through vital record	s checks. <sup>220, 221,</sup>
222, 223	<del></del>	!
b6 b7¢	Alma Smith Carthan Crosby Smith Elizabeth Smith  Emmett LouisTill	
	(2.) Laboratory Results: A blood sample and two bucc	: al swabs were
obtaine	ed from for mtDNA comparison purposes. 224 A piece of muscl	e tissue was
obtaine	ed from the remains exhumed on June 1, 2005. The mtDNA sequences obtained	d from the
specim	ens contributed by and the muscle tissue from the remains are	the same.
Theref	ore, Emmett Till cannot be excluded as the source of the muscle tissue. A sear	ch of the
mtDN.	A population database available at the time of testing revealed two observation	s of this
sequen	ce in the African American population, with 1,148 individuals represented. The	ie upper bound
freque	ncy for this occurrence is .42%. <sup>225</sup>	
		÷ •
220		; 1
221 222		Misc o/s

b6 b7C

106

- Birth Certificate of Emmett Louis Till

# mtDNA Sequencing Results

Specimen	K4 Muscle Tissue from Remains	K8 Blood Stain From	b6 b7c
Range	np 15998-16389	. np 15998-16389	} "
HVI	16124 C 16223 T 16319 A	16124 C 16223 T 16319 A	
Range	np 49-408	np 49-408	
HVII	73 G 150 T 152 C 263 G 309.1 C 315.1 C	73 G: 150 T 152 C 263 G 309.1 C* 315.1 C	
		*C8TC6-Major C9TC6	,

e. Anthropological Examination: During the autopsy process, anthropological examinations were conducted and the following conclusions reached: 226

(1.) Observations of age at death factors are consistent with the known age at death of Emmett Till of 14 years. In particular, an age at death of approximately 14 years is suggested by the extent of dental formation, bone development, and epiphyseal union.

(2.) The cranium exhibited extensive fractures with areas of missing bone, with the fractures concentrated in areas of the cranial vault and base. No evidence of healing was associated with the fractures and they did not display evidence of having been produced during exhumation and examination. The characteristics of the fractures are consistent with having been produced at or about the time of death.

Misc O/S

(in

	(3.) Areas of radiodensity were noted during radi	ographic
	·	•
	19	•
examination and samples we	ere collected.	

(4.) Deposits of dark, metallic-appearing material were noted during examination of the cranial skeletal remains. Samples of these deposits were collected for further examination.

# f. Laboratory Results:

- (1.) Lead Fragments: Four of the lead fragments recovered during autopsy were found to be consistent in their remaining physical characteristics with deformed shot pellets. The weights of these pellets are consistent with either number 7<sup>1/2</sup> or number 8 lead shot pellets. <sup>227</sup>
- (2.) Metallic Deposits: The deposits of dark, metallic-appearing material collected during the anthropological examination were found to contain lead residue. <sup>228</sup>
- g. <u>Ammunition Data</u>: Remington Arms Company manufactured two .45 caliber pistol cartridges prior to 1955 which contained shot, the M12 and the M15 cartridges. Each of these cartridges contained number 7<sup>1/2</sup> chilled lead shot and were manufactured for the Army Air Force to be utilized by aircraft combat crews for survival purposes. <sup>229</sup>

advised that his was very accurate with his .45 caliber pistol and that "I can tell ya how good he was with that old pistol. I seen him shoot bumble bees out of the air with it." 230

227		 
228		
223		
236		
	 37.07	 

Misc O/S

108

LAW ENFORCEMENT SENSITIVE

This document contains neither recommendations nor conclusions of the FBI. It is the property of the FBI and is loaned to your agency; it and its contents are not to be distributed outside your agency.

bő b7C



· M12 (left) and two versions of M15 Ammunition

h. <u>Processing of Evidence</u>: Following the June 2, 2005 autopsy of the remains removed from the gravesite alleged to contain the remains of Emmett Till evidence collected was processed and forwarded to the laboratory. <sup>231, 232</sup>

i. Anatomic Diagnosis: 233

mouth.

- (1.) Gunshot wound of the head.
- (2.) Multiple comminuted skull fractures.
- (3.) Multiple lead fragments recovered from head and skull.
- (4.) Fractures of the right and left wrist bones.
- (5.) Fracture of the distal left femur.
- (6.) Embalmed body with numerous venting incisions in the skin and floor of
  - (7.) Missing left upper central incisor with open socket.

Misc O/S

τν

j. Medical Examiner's Opinion: Emmett Louis Till died of a gunshot wound

of the head. Manner of death: homicide. 234

